

Revista Española de Cirugía Oral y Maxilofacial

www.revistacirugiaoralymaxilofacial.es



Original

Pleomorphic adenoma of palatal minor salivary glands

Afrah A. Khalil*1, Tahrir N. Aldelaimi2 and Suzan M. Abdulkaream3

¹Assistant Professor & Oral and Maxillofacial Pathologist. Department of Oral Diagnosis, College of Dentistry, University Of Anbar. Ramdi, Iraq. ²Professor & Consultant, Department of Oral and Maxillofacial Surgery. College of Dentistry. University Of Anbar, Ramadi Teaching Hospital. Ramadi, Iraq. ³Consultant Histopathologist, Department of Histopathology. Ramadi Teaching Hospital. Anbar Health Directorate. Ramadi, Iraq

ARTICLE INFORMATION

Article history:

Received: 18 de diciembre de 2024 Accepted 18 de febrero de 2025

Keywords:

Histopathology, laser, immunohistochemistry, oral pathology, tumors.

ABSTRACT

Background: The majority of documented series contain tumors involving both major and minor glands, although salivary gland tumors are rare. Intraoral small salivary gland tumors have been the exclusive subject of only few series. The aim was to report the clinicopathological characteristics of pleomorphic adenoma of palatal minor salivary gland that removed using diode laser 980 nm and 940 nm.

Patients and methods: A Twelve patients, seven males and five females, ages 26 to 78, with pleomorphic adenoma of the minor salivary gland were examined clinicopathologically, and the treatment of these tumors is reviewed. The patients received laser ablation utilizing diode lasers with wavelengths of 980 nm and 940 nm.

Results: This study showed that pleomorphic adenoma is most prevalent in the fourth decade of life with a male predilection (7 were males [58 %] and 5 were females [42 %]), with male to female ratio of 1:1.1.8 cases (67 %) were located in the hard palate.

Conclusions: Minor salivary gland occurrences are rare, thus getting the right diagnosis as soon as possible is crucial since prompt treatment initiation enables efficient management and enhances patient outcomes.

Adenoma pleomórfico de glándulas salivales menores palatinas

Palabras clave:

Histopatología, láser, inmunohistoquímica, patología oral, tumores.

RESUMEN

Antecedentes: La mayoría de las series documentadas contienen tumores que afectan tanto a glándulas mayores como menores, aunque los tumores de glándulas salivales son poco frecuentes. Los tumores intraorales de glándulas salivales pequeñas han sido objeto exclusivo

*Correspondence:

E-mail: den.afrah.aldelaimi@uoanbar.edu.iq, Afrah.adnan.khalil@gmail.com (Afrah A. Khalil). http://dx.doi.org/10.20986/recom.2025.1587/2024

1130-0558/© 2024 SECOM CyC. Publicado por Inspira Network. Este es un artículo Open Access bajo la licencia CC BY-NC-ND (http://creativecommons.org/licenses/by-nc-nd/4.0/).

de pocas series. El objetivo fue informar de las características clínico-patológicas del adenoma pleomórfico de glándula salival menor palatina que se extirpó utilizando láser de diodo de 980 nm y 940 nm.

Pacientes y métodos: A doce pacientes, siete varones y cinco mujeres, de edades comprendidas entre 26 y 78 años, con adenoma pleomórfico de la glándula salival menor, fueron examinados clínico-patológicamente y se revisó el tratamiento de estos tumores. Los pacientes recibieron ablación por láser utilizando láseres de diodo con longitudes de onda de 980 nm y 940 nm. Resultados: Este estudio mostró que el adenoma pleomórfico es más prevalente en la cuarta década de la vida, con una predilección masculina (7 eran varones [58 %] y 5 eran mujeres [42 %]), con una proporción hombre-mujer de 1:1,1. En 8 de los casos (67 %) se localizaron en el paladar duro.

Conclusiones: Las afecciones menores de las glándulas salivales son raras, por lo que es crucial obtener el diagnóstico correcto lo antes posible, ya que el inicio rápido del tratamiento permite una gestión eficaz y mejora los resultados del paciente.

INTRODUCTION

Salivary glands are exocrine glands responsible for saliva secretion. Humans have three major salivary glands (parotid, submandibular, and sublingual). In addition, more than 800 minor salivary glands are distributed everywhere, including the sinonasal cavity and oral cavity, and might involve the pharynx, larynx, trachea, lungs, and middle ear cavity¹⁻³. However, it is mostly presented along the submucosa of the lip, cheek, soft or hard palate, and floor of the mouth. Tumors, benign or malignant, affect the major and minor salivary glands at different rates. Minor salivary gland tumors represent < 25 % of intraoral salivary neoplasms with the majority of tumors being malignant. These tumors have explicit characteristics regarding their frequency, distribution, and clinical behavior^{4,5}. Despite the relatively low frequency of occurrence of these lesions, they represent a diverse group of neoplasms with a vast range of histological types and growth modes. They may appear at any age, mostly occurring for benign lesions in the fourth decade of life^{6,7}. Pleomorphic adenoma of the minor salivary gland is mostly present in the hard palate. With a wide variety of histological characteristics and development patterns, minor salivary gland tumors are a diverse category of neoplasms. Incomplete surgical excision of these tumors has a significant recurrence rate, and malignant transformation must be taken into account8. According to reported literatures; the majority of women are affected by minor salivary gland tumors^{3,7}, which are primarily found on the palate, lips, cheek mucosa, tongue, and floor of the mouth. They are glandular in origin in the head and neck and typically manifest as a mobile, slowly growing, firm swelling that is painless and does not cause ulceration of the mucosa on top9. Since lasers are extremely effective scalpels for the excision of tumors in oral and maxillofacial surgery with the greatest amount of tissue preservation, they are increasingly the treatment of choice for both patients and clinicians. However, surgical management of orofacial tumors presents significant challenges due to their proximity to sensitive areas of the mouth and face. The maxillofacial surgeon selected the surgical manipulation modalities based on the clinical examination and compiled diagnostic data, taking into account the least amount of deformity, minimal scarring, and quick recovery 10,11. The objective was to document the clinicopathological features of pleomorphic adenoma of the palatal minor salivary gland excised utilizing diode lasers at 980 nm and 940 nm.

PATIENTS AND METHODS

This prospective clinicopathological study included patients who attended the department of Maxillofacial Surgery, Ramadi Teaching Hospital and Private Clinic at Ramadi, Anbar Health Directorate with soft tissue swelling that involved the soft and/or hard palate. The patients' names, age, gender, tumor location, and symptoms were among the demographic information. In order to assess the lesions in terms of location, shape, color of the overlying tissue, size, surface texture, consistency, fluctuation, and examinations of locoregional lymph nodes, both intraoral and extraoral clinical examinations were carried out by careful inspection and gentle digital palpation of the soft and bony tissues (Table I). The medical laboratory investigations were requested as needed depending on the medical history. The radiographical examination was conducted using conventional radiography, computed tomography (CT), ultrasonic examination with fineneedle aspiration cytology (FNAC) for initial diagnosis of the referred case; It is a straightforward and acceptable procedure for examining patients with pathological disorders, such as inflammations and masses, after anesthesia. It involves using an 18-gauge needle attached to a 5-milliliter syringe in accordance with specified cytological protocols.

All cases were prepared for laser surgical procedures including safety goggles should be used to protect the skin and eyes during laser surgery that uses a diode laser with a wavelength of 940 nm or 980 nm and a power of 1.4-1.8 W in CP1 mode with a fiber optic delivery system. The surgical procedures were carried out under local anesthesia (2 % lidocaine injection) for complete ablation of the mass with a safe margin of 1 mm and deep to the underlying bone. Each patient received a prescription for medication, including metronidazole, non-steroidal anti-inflammatory analgesics, and appropriate antibiotics, along with postoperative instructions and intraoral antisepsis using Listerine mouthwash for 30 seconds throughout postoperative period (Figure 1).

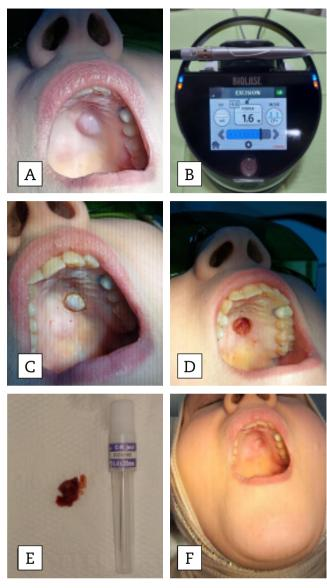

Figure 1. A: preoperative view. B: laser parameter installation. C: laser application and demarcation. D: laser ablation of the tumor. E: Gross specimen of the tumor. F: postoperative view showing complete healing.

In order to confirm the diagnosis, two independent oral pathologists and a general pathologist examined the entire set of samples at the Histopathology department using paraffin embedding blocks and stained them with hematoxylin and eosin (H & E) for histopathological and immunohistochemical (IHC) analysis. Serial sections were produced for each formalin-fixed paraffin-embedded specimen in the manner described below: For routine Haematoxylin and Eosin staining (H&E), sections of each block of the investigated sample with a thickness of 5 µm were placed on glass slides for histopathological assessment.

For each specific antibody (P63, S100), additional 5µm sections were obtained and mounted on positively charged microscope slides using the suggested dilution. According to the manufacturer's data sheets and earlier research, tumor

cells with clear brown cytoplasmic staining were regarded as positive in actin, and cytoplasmic or cytoplasmic/nuclear cells were regarded as positive in S100 and P63 immunostaining patterns. Myoepithelial cells, ductal cells, and chondromyxoid regions were assessed by immunohistochemistry in pleomorphic adenoma. If the analyzed slides show any positive expression of tumor cells, the case is deemed positive; if not, it is deemed negative (Figure 2).

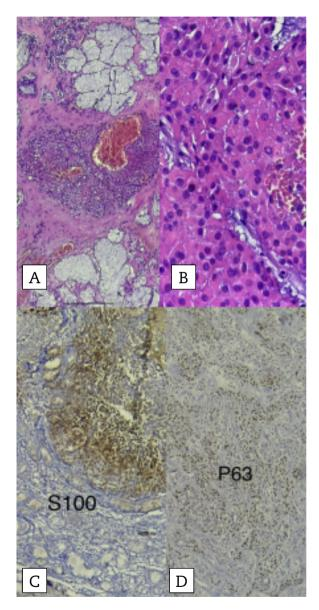

Figure 2. A and B: histopathological confirmation H&E (10X, 40X) reveals a classic pleomorphic adenoma consisting of nests of squamous epithelia with prominent intercellular bridges, a sheet of characteristic plasmacytoid myoepithelial cells, a thin layer of dense fibrous capsule, a number of keratin pearls, and nests of myoepithelial cells in a dense hyalinized stroma. C and D: immunhistochemical expression of S100 and P63 showing posaitive expression in myoepithelial cells' nuclei of the normal glandular parenchyma.

Variable	N (%)
Age groups per years	
≤ 40	9
> 40	3
Total	12 (100 %)
Gender	
Male	7
Female	5
Total	12 (100 %)
Duration per months	
< 6	9
≥ 6	3
Total	12 (100 %)
Site	
Hard palate	8
Soft palate	4
Total	12 (100 %)
Presentation	
Nodule	10
Ulcerative nodule	2
Total	12 (100 %)
Size	
1 cm	5
2 cm	4
≥ 3 cm	3
Total	12 (100 %)

Every clinical and histological technique was carried out in compliance with the Helsinki Declaration of 1975, as amended in 2008, and the ethical guidelines of the relevant institutional or regional council on human experimentation.

Patients were closely monitored throughout their followup visits for two years after the end of treatment. Their total happiness with the treatment was documented during this time, as were any issues that arose. Following the last treatment, patients were closely observed at 6-month intervals during follow-up appointments. Throughout the follow-up time, their general level of happiness was noted, along with any issues that came up. Ethical approvals for the study were obtained from the University of Anbar / Ethical Approval Committee (181 on August 20, 2024). All data and materials used and analysed during the current study are available from the corresponding author. All the data were statistically analyzed using SPSS software version 26 as non-parametric data and tested by descriptive frequencies for each studied case and variable alone, followed by a ratio-statistics test for each separately.

RESULTS

Twelve patient data sheets that involved pleomorphic adenoma of the minor salivary gland were treated by laser ablation using diode laser 940 nm or 980nm. Regarding age and gender, with age range from 34 years old to 72 years old, mean age 47 years old, SD \pm 0.5. This study showed that pleomorphic adenoma is most prevalent was 9 (75 %) in age above 40 years old with a male predilection including 7 (58 %) were males and 5 (42 %) were females with male to female ratio of 1:1.1. About 8 (67 %) of the cases were located in the hard palate and 4 (33 %) were located in soft palate. 5 cases size 1 cm, 4 cases size 2 cm, and 3 cases size \geq 3 cm), about 10 (83 %) presented as mass while 2 (17 %) presented as ulcerative nodule, no patient reported recurrence of pleomorphic adenomas during the follow up period of two years post laser surgery and there was complete healing with good function and aesthetic outcome.

DISCUSSION

The field of craniofacial surgery is seeing an increase in the use of laser technology due to its rapid development. Therefore, it becomes crucial for the surgeon to learn about it in order to carry out surgical treatments more successfully and efficiently. Finding the circumstances in which a laser would be more effective than traditional methods and applying them is crucial. Additionally, the surgeon needs to understand safety concerns and adhere to safety protocols. The laser has significant antibacterial efficacy, diminishing the necessity for antibiotics and the incidence of infection complications, even in instances of secondary intention wound healing. In this clinicopathological investigation, the use of laser allowed for the surgical operation to be performed in an outpatient environment, economic resources as well as saving time 10,11.

The WHO's pathological classification of salivary gland tumors has been adopted globally and has proven to be the most practical in day-to-day practice. Few papers concentrate solely on minor salivary gland tumors, while the majority of studies on salivary neoplasms cover both the major and minor salivary glands^{12,13}.

Rare neoplasms of the upper aerodigestive tract are tumors that start in the minor salivary glands. Although pleomorphic adenomas are typically well-defined or encapsulated, tumor extension into the capsule is a frequent occurrence, and occasionally tumor lobules may seem entirely distinct from the main tumor mass. The most recent benign salivary gland tumor is called pleomorphic adenoma. Differentiated morphologically by a two-phase paradigm that incorporates the components of mesenchymal and epithelial 14,15. The modulated myoepithelial cells might play an essential role in its histologic distinction by forming an extracellular matrix.

Pleomorphic adenoma usually presents clinically as a sluggish-growing, painless lump that might present for several years, according to physical examination, cytology, and histopathology and CT scans are helpful techniques to determine the site and size of the neoplasm and its extension to nearby areas, especially bone¹⁶. Most of the affected patients in this study were in fourth decay of life which showed that

the pleomorphic adenoma of minor salivary glands occurred in the third and fourth decades. The surgical approach by laser ablation for treated cases with a 1mm safe margin, and since these tumors do not invade the periosteum, there was no request to shave the bone. In this study, the recurrence rate after excision of the lesion was negative 17,18.

Pleomorphic adenoma's histopathological characteristics include a varied epithelial pattern inside a loosely fibrous stroma that might be mucoid, chondroid, or myxoid. Ductal structures, which are frequently bilayered, are prevalent, and the epithelium is typically organized in sheets or strands. The diagnosis was supported by tubular and ductular patterns lined by single to double layered cuboidal cells with a large darkly stained nucleus in the center and eosinophilic cytoplasm interspersed between large myxoid areas. Lesions in the minor glands are frequently more solid or cellular than those seen in the major glands, and the myoepithelial cells are frequently polygonal with a pale eosinophilic cytoplasm giving an epithelioid or plasmacytoid phenotype. There is no connective tissue capsule ^{16,19,20}.

By distinguishing benign from malignant disease, fine-needle aspiration cytology helps in surgical planning and provides more precise patient counseling. The preoperative diagnosis of pleomorphic adenoma is more accurately made by FNAC and an correct histological diagnosis requires excisional biopsy, and meticulous preoperative planning is required to determine the optimal surgical strategy for achieving total excision. The standard of therapy for suspected pleomorphic adenomas of the palate is to completely remove the lesion, just like with any other pleomorphic adenoma. When the lesion is enucleated or the capsule is dissected and the tumor spills intraoperatively, a high recurrence rate is noted. If the bone is invaded, it is highly advised that it be removed^{7,21}.

The most frequent tumor in the salivary glands is pleomorphic adenoma, which most often develops in the parotid gland and, among smaller salivary glands, most typically in the palatine gland. The parotid gland is said to be the most prevalent site of Pleomorphic adenoma occurrence, while the palate is the most common intraoral location. It can be difficult to get the correct diagnosis. S100 and P63 proteins were first thought to be the most widely used markers for myopeithelial cells since they were found in healthy salivary glands using fine needle aspiration cytology and immunohistochemistry. Both S100 and P63 protein expression in the current investigation was primarily luminal and negatively expressed by myopeithelial cells^{13,22,23}.

CONCLUSION

During the quick follow-up visits, the use of diode laser ablation at wavelengths of 980 and 940 nm, along with a safety margin, yielded satisfactory results in terms of both operative and aesthetic impacts. The preferred course of treatment is complete wide local surgical excision. Longer patient follow-up is necessary to identify late recurrences. Because they are in charge of critically analyzing the patient's comprehensive clinical, radiographic, and histological examination, oral pathologists significantly aid in the diagnosis of oral lesions.

CONFLICT OF INTEREST

All authors declare no conflicts of interest/competing interests in this study.

AVAILABILITY OF DATA AND MATERIAL

The data used to support the findings of this study are available from the corresponding author upon request.

AUTHOR CONTRIBUTIONS

Sample collection, data curation, histopathology and formal analysis were made by "ADK".

Supervision, conceptualization, methodology, surgery, and writing the original draft were made by "TNA". Histopathology, immunohistochemistry, reviewing editing of the manuscript was made by "SMA".

AUTHORSHIP CONFIRMATION

We confirm that the manuscript "Pleomorphic adenoma of palatal minor salivary glands" has been read and approved by all named authors and that there are no other persons who satisfied the criteria for authorship but need to be listed. We further confirm that all have approved the order of authors listed in the manuscript of us.

ACKNOWLEDGMENT

All authors declare that no funds were received in this study.

INFORMED CONSENT

Informed consent was obtained from all individuals or their guardians included in this study.

REFERENCES

- Jones RH, Findlay GJ. The management of benign salivary disease: a case series. Aust Dent J. 2013;58(1):112-6. DOI: 10.1111/adj.12026.
- Aldelaimi TN, Khalil AA. Maxillary Sinus Augmentation. J Craniofac Surg. 2016;27(6):e557-9. DOI: 10.1097/SCS.00000000000002864.
- Ansari MH. Salivary gland tumors in an Iranian population: a retrospective study of 130 cases. J Oral Maxillofac Surg. 2007;65(11):2187-94. DOI: 10.1016/j.joms.2006.11.025.
- Hakeem AH, Hazarika B, Pradhan SA, Kannan R. Primary pleomorphic adenoma of minor salivary gland in the parapharyngeal space. World J Surg Oncol. 2009;7:85. DOI: 10.1186/1477-7819-7-85
- Nonitha S, Yogesh TL, Nandaprasad S, Maheshwari BU, Mahalakshmi IP, Veerabasavaiah BT. Histomorphological comparison of pleomorphic adenoma in major and minor salivary glands of oral cavity: A comparative study. J Oral Maxillofac Pathol. 2019;23(3):356-62. DOI: 10.4103/jomfp.JOMFP_91_19.

- Rahnama M, Orzędała-Koszel U, Czupkałło L, Lobacz M. Pleomorphic adenoma of the palate: a case report and review of the literature. Contemp Oncol (Pozn). 2013;17(1):103-6. DOI: 10.5114/wo.2013.33438.
- Chidzonga MM, Lopez Perez VM, Portilla Alvarez AL. Pleomorphic adenoma of the salivary glands. Clinicopathologic study of 206 cases in Zimbabwe. Oral Surg Oral Med Oral Pathol Oral Radiol Endod. 1995;79(6):747-9. DOI: 10.1016/s1079-2104(05)80310-5.
- Kokubun K, Chujo T, Yamamoto K, Akashi Y, Nakajima K, Takano M, et al. Intraoral Minor Salivary Gland Tumors: A Retrospective, Clinicopathologic, Single-Center Study of 432 Cases in Japan and a Comparison with Epidemiological Data. Head Neck Pathol. 2023;17(3):739-50. DOI: 10.1007/s12105-023-01551-z
- Kusama K, Iwanari S, Aisaki K, Wada M, Ohtani J, Itoi K, et al. Intraoral minor salivary gland tumors: a retrospective study of 129 cases. J Nihon Univ Sch Dent. 1997;39(3):128-32. DOI: 10.2334/josnusd1959.39.128.
- Aldelaimi AA, Ahmed RF, Enezei HH, Aldelaimi TN. Gummy smile esthetic correction with 940 nm Diode Laser. Int Med J. 2019;26(6):1-3.
- Aldelaimi TN, Khalil AA. Clinical Application of Diode Laser (980 nm) in Maxillofacial Surgical Procedures. J Craniofac Surg. 2015;26(4):1220-3. DOI: 10.1097/SCS.000000000001727.
- 12. Toida M, Shimokawa K, Makita H, Kato K, Kobayashi A, Kusunoki Y, et al. Intraoral minor salivary gland tumors: a clinicopathological study of 82 cases. Int J Oral Maxillofac Surg. 2005;34(5):528-32. DOI: 10.1016/j.ijom.2004.10.010.
- 13. Wang D, Li Y, He H, Liu L, Wu L, He Z. Intraoral minor salivary gland tumors in a Chinese population: a retrospective study on 737 cases. Oral Surg Oral Med Oral Pathol Oral Radiol Endod. 2007;104(1):94-100. DOI: 10.1016/j.tripleo.2006.07.012.
- Thotambailu AM, Bhandary BSK. A Study of Clinicopathological Profile of Salivary Gland Swellings. Indian J Otolaryngol Head Neck Surg. 2019;71(Suppl 1):253-7. DOI: 10.1007/s12070-018-1258-y.

- Venkata V, Irulandy P. The frequency and distribution pattern of minor salivary gland tumors in a government dental teaching hospital, Chennai, India. Oral Surg Oral Med Oral Pathol Oral Radiol Endod. 2011;111(1):e32-9. DOI: 10.1016/j.tripleo.2010.08.019.
- Aldelaimi AA, Enezei HH, Aldelaimi TN, Mohammed KA, Al-Ani RM. Salivary Gland Diseases: A Retrospective Clinicopathological Study of 159 Cases. Cureus. 2022;14(9):e29589. DOI: 10.7759/cureus.29589.
- Wyszyńska-Pawelec G, Gontarz M, Zapała J, Szuta M. Minor salivary gland tumours of upper aerodigestive tract: a clinicopathological study. Gastroenterol Res Pract. 2012;2012:780453. DOI: 10.1155/2012/780453.
- Hellquist H, Paiva-Correia A, Vander Poorten V, Quer M, Hernandez-Prera JC, Andreasen S, et al. Analysis of the Clinical Relevance of Histological Classification of Benign Epithelial Salivary Gland Tumours. Adv Ther. 2019;36(8):1950-74. DOI: 10.1007/s12325-019-01007-3.
- 19. Yih WY, Kratochvil FJ, Stewart JC. Intraoral minor salivary gland neoplasms: review of 213 cases. J Oral Maxillofac Surg. 2005;63(6):805-10. DOI: 10.1016/j.joms.2005.02.021.
- Lee JH, Kang HJ, Yoo CW, Park WS, Ryu JS, Jung YS, et al. PLAG1, SOX10, and Myb Expression in Benign and Malignant Salivary Gland Neoplasms. J Pathol Transl Med. 2019;53(1):23-30. DOI: 10.4132/jptm.2018.10.12.
- Swid MA, Li L, Drahnak EM, Idom H, Quinones W. Updated Salivary Gland Immunohistochemistry: A Review. Arch Pathol Lab Med. 2023;147(12):1383-9. DOI: 10.5858/arpa.2022-0461-RA.
- Baněčková M, Uro-Coste E, Ptáková N, Šteiner P, Stanowska O, Benincasa G, et al. What is hiding behind S100 protein and SOX10 positive oncocytomas? Oncocytic pleomorphic adenoma and myoepithelioma with novel gene fusions in a subset of cases. Hum Pathol. 2020;103:52-62. DOI: 10.1016/j.humpath.2020.07.009.
- Toper MH, Sarioglu S. Molecular Pathology of Salivary Gland Neoplasms: Diagnostic, Prognostic, and Predictive Perspective. Adv Anat Pathol. 2021;28(2):81-93. DOI: 10.1097/ PAP.00000000000000291